## CARDIAC SURGERY WILEY

# The dawn of surgical treatment of aortic insufficiency

Igor Vendramin MD<sup>1</sup> | Uberto Bortolotti MD<sup>1</sup> | Aldo D. Milano MD, PhD<sup>2</sup> | Ugolino Livi MD<sup>1</sup>

<sup>1</sup>Cardiothoracic Department, University Hospital, Udine, Italy <sup>2</sup>Division of Cardiac Surgery, University Hospital, Bari, Italy

Correspondence: Uberto Bortolotti, MD, Cardiothoracic Department, University Hospital, P. le S.M. Misericordia 15, Udine 33100, Italy. Email: uberto48@gmail.com

**KEYWORDS** 

aorta and great vessels

"Failure is success in progress"

- Albert Einstein (1879–1955)

Before the development and introduction in the clinical practice of the heart-lung machine in 1953, to allow intracardiac procedures to be performed under cardiopulmonary bypass (CPB),<sup>1</sup> certain cardiac operations could be accomplished only on a beating heart under mild hypothermia or with the use of cross-circulation, as utilized by Walton C. Lillehei to successfully repair even complex congenital heart malformations.<sup>2</sup>

In 1953, Hufnagel (Figure 1) and Harvey reported the successful implantation of a ball valve prosthesis into the thoracic aorta<sup>3</sup> (Figure 2). This historical operation was performed on September 11, 1952 at Georgetown University Hospital in Washington, DC, in a female patient with severe aortic valve insufficiency.<sup>4</sup> This device, designed to replicate the mechanism of a liquor bottle stopper, produced almost one century ago,<sup>3</sup> consisted in a tubular chamber, with an inlet and an outlet, containing a hollow ball to reduce its gravity; indeed, a pressure of just 5 mmHg was enough to move the poppet in a completely open or closed position.<sup>5</sup> The whole device was molded from a single piece to obtain a smooth surface. Initially, the entire prosthesis was made of methyl methacrylate (Lucite); subsequently the ball was changed with one made by a hollow nylon core covered by silicone rubber to reduce prosthetic noise.

As Hufnagel himself stated: "This valve was developed for the treatment of aortic insufficiency and to serve as a prototype to test the possibility that a valvular prosthesis would satisfactorily function within the cardiovascular system."<sup>6</sup> In those years the CPB machine was still unavailable while replacement of the ascending aorta had not yet

been performed. Therefore, Hufnagel was forced to insert this device into the descending aorta and implanting a prosthesis in that location was certainly made possible by the demonstration that the thoracic aorta could be safely temporarily clamped, as occurred during the first landmark operations performed by Robert Gross to close a patent ductus arteriosus or repair an aortic coarctation.<sup>7,8</sup>

The operation to implant the Hufnagel prosthesis was performed through a standard posterolateral thoracotomy incision through the 5th intercostal space with the patient placed in the right lateral decubitus. As described by Hufnagel himself, the prosthesis was implanted in the descending aorta just below the takeoff of the left subclavian artery.<sup>5</sup> Toinsert the prosthesis (Figure 3), following proximal and distal cross-clamping, a transverse segment of the descending thoracic aorta was excised and the prosthesis inserted into both cut ends of the aorta; the prosthesis was fixed in place using flexible rings at the grooves present on the outer surface at both ends of the valve; occasionally, at the end of the procedure the aorta was wrapped with fabric material. Details of the operation, with some technical modifications, have also been described in the report by Conklin et al.<sup>9</sup> Duration of valve implantation was generally performed in less than 10 min since aortic clamping >15 min was considered unsafe.<sup>6</sup>

Hufnagel reported in 1976 a series of 5 patients operated between 1953 and 1959.<sup>6</sup> Four of these patients underwent subsequently prosthetic aortic valve replacement in the subcoronary position, but the original Hufnagel prosthesis was reported to function well up to 21 years without significant complications related to the original device.

This is an open access article under the terms of the Creative Commons Attribution License, which permits use, distribution and reproduction in any medium, provided the original work is properly cited.

<sup>© 2022</sup> The Authors. Journal of Cardiac Surgery published by Wiley Periodicals LLC.

# 2 WILEY- CARDIAC SURGERY



**FIGURE 1** Charles A. Hufnagel (1916–1989) (reproduced with permission from the Georgetown University Archives)



**FIGURE 2** Original Hufnagel's ball valve prosthesis (reproduced with permission by Division of Medicine and Science, National Museum of American History, Smithsonian Institution, Washington, DC).

In 1975, Fishbein and Roberts described the clinical and pathological observations in 2 patients who died between 11 and 13 years following implantation of a Hufnagel prosthesis.<sup>10</sup> Despite the extended survival they did not find any signs of thrombosis, ball variance or hemolysis at necropsy. Based on these findings, they suggested that replacing the Hufnagel prosthesis at future operations on the aortic valve would have been unwise.<sup>10</sup>

The Hufnagel caged-ball prosthesis was viewed more like an aortic-assist device, since it did not replace the aortic valve, but was mainly designed with the aim of assisting patients with significant aortic valve incompetence; indeed, it reduced significantly aortic regurgitation but could not completely control *"all of the aortic leaks"* because the poorly functioning native aortic valve remained untouched; nevertheless, in many patients clinical improvement occurred even at long-term follow-up.<sup>6</sup>

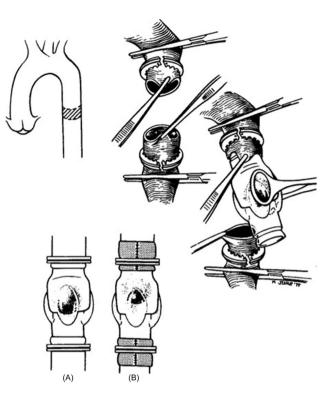

**FIGURE 3** Drawing of the implantation technique of the Hufnagel prosthesis (reproduced with permission from Reference #10). (A) prosthesis in place fixed with flexible rings at both extremities; (B) Both prosthetic ends were at times reinforced with fabric.

Interestingly, 40 years later, the Hufnagel principle was revitalized by Cale et al.<sup>11</sup> who reported 4 patients with malfunction of biological prostheses following aortic valve replacement who were considered at extremely high risk for reoperation or even inoperable; in all of them a mechanical prosthesis was implanted into the thoracic aorta with clinical improvement up to 6 years postoperatively.

The first aortic and mitral caged-ball mechanical prostheses were implanted in orthotopic position in 1960 and dramatically changed the outlook of patients with cardiac valve disease.<sup>12,13</sup> This year marks the 70th anniversary of the first implantation of an artificial prosthesis as performed by Hufnagel to relieve aortic valve incompetence. This milestone operation, and those which followed shortly thereafter, demonstrate the courage of talented pioneers which, after a long and exciting journey full of hopes and realities, failures, and successes, allowed cardiac surgery to reach today results certainly unexpected seven decades ago. Therefore, the new generations must be grateful to all the work done in the past few years if at present, starting from the first caged-ball prosthesis model, they can have available extremely reliable cardiac valve substitutes for an optimal care of their patients.

#### ACKNOWLEDGMENT

Open Access Funding is provided by Universita degli Studi di Udine within the CRUI-CARE Agreement.

## CONFLICT OF INTEREST

The authors declare no conflict of interest.

### REFERENCES

- Gibbon HJ, Jr. The development of heart-lung apparatus. Am J Surg. 1978;135:609-619.
- Lillehei CW, Cohen M, Warden HE, Varco RL. The direct-vision of intracardiac correction of congenital anomalies by controlled cross circulation; results in thirty-two patients with ventricular septal defects, tetralogy of fallot, and atrioventricularis communis defects. *Surgery*. 1955;38:11-29.
- Hufnagel CA, Harvey WP. The surgical correction of aortic regurgitation preliminary report. Bull Georgetown Univ Med Center. 1954;6:60-61.
- 4. Cervantes J. Fiftieth anniversary of the first aortic valve prosthesis implantation. *Langenbecks Arch Surg.* 2003;388:366-367.
- Hufnagel CA, Harvey WP, Rabil PJ, McDermott TF. Surgical correction of aortic insufficiency. Surgery. 1954;35:673-683.
- Hufnagel CA, Gomes NM. Late follow-up of ball-valve prostheses in the descending thoracic aorta. J Thorac Cardiovasc Surg. 1976;72:900-909.
- 7. Gross RE, Hubbard JP. Surgical ligation of a patent ductus arteriosus: report of first successful case. JAMA. 1939;112:729-731.
- Gross RE, Hufnagel CA. Coarctation of aorta: experimental studies regarding its surgical correction and report. *New England J Med.* 1945;233:287-293.

 Conklin WS, Grismer JT, Aalpoel JA. Hufnagel valve surgery for aortic insufficiency: technical considerations and report of cases. *J Thorac Surg.* 1959;32:238-246.

CARDIAC SURGERY -WILEY-

- Fishbein MC, Roberts WC. Late postoperative anatomic observations after insertion of Hufnagel caged-ball prosthesis in descending thoracic aorta. *Chest.* 1978;65:6-11.
- Cale ARJ, Sang CTM, Campanella C, Cameron EWJ. Hufnagel revisited: a descending thoracic aortic valve to treat prosthetic valve insufficiency. Ann Thorac Surg. 1993;55:1218-1221.
- 12. De Martino A, Milano AD, Thiene G, Bortolotti U. Diamond anniversary of mechanical heart valve prostheses. A tale of cages, balls and discs. *Ann Thorac Surg.* 2020;110:1427-1433.
- 13. De Martino A, Milano AD, Thiene G, Della Barbera M, Bortolotti U. The caged-ball prosthesis 60 years later: a historical review of a cardiac surgery milestone. *Texas Heart Inst J*. 2022;49:e207267.

How to cite this article: Vendramin I, Bortolotti U, Milano AD, Livi U. The dawn of surgical treatment of aortic insufficiency. *J Card Surg.* 2022;1-3. doi:10.1111/jocs.16851