CASE REPORT

BMC Pregnancy and Childbirth

Open Access

Rare spontaneous monochorionic dizygotic twins: a case report and a systematic review



Giulia Trombetta¹, Dora Fabbro², Eliana Demori², Lorenza Driul^{1,3}, Giuseppe Damante^{2,3*} and Serena Xodo^{1,4*}

Abstract

Background: Monochorionic dizygotic twins are a rare condition, mostly related to assisted reproductive technology. This type of twinning is burdened by the same risk of pregnancy complications found in monochorionic monozygotic pregnancies.

Case presentation: We report a case of spontaneous monochorionic dizygotic twins sharing situs inversus abdominalis and isolated levocardia, with only one twin affected by biliary atresia with splenic malformation syndrome. We also conducted a literature review of the 14 available documented monochorionic dizygotic twin gestations spontaneously conceived.

Conclusions: It is still unclear how this unusual type of twinning can occur in spontaneous conception. The evidence so far suggest the importance to timely diagnose the chorionicity, in order to adequately manage the typical complications associated with monochorionicity.

Keywords: Monochorionic dizygotic twins, Situs inversus, Biliary atresia splenic malformation

Background

Monochorionic dizygotic (MCDZ) twins are a rare condition, mostly related to assisted reproductive technology (ART) [1]. Here we present a case of spontaneous monochorionic dizygotic twins with isolated levocardia and a normal cardiac structure, situs inversus abdominalis, discordant for abdominal anomalies, with only one twin affected by biliary atresia with splenic malformation syndrome (BASM).

We reviewed all cases of spontaneous monochorionic dizygotic twins reported in literature, highlighting the clinical features, the obstetrical implications and

*Correspondence: giuseppe.damante@asufc.sanita.fvg.it; serenaxodo@yahoo.it

² Istituto Di Genetica Medica, Azienda Sanitaria Universitaria Friuli Centrale, Udine, Italy

⁴ Department of Gynecology and Obstetrics, Azienda Sanitaria Universitaria Friuli Centrale, Presidio Ospedaliero Santa Maria della Misericordia, Udine, UD, Italy

Full list of author information is available at the end of the article

the challenges related to this unusual and still not fully known twinning event.

Case presentation

A 27-year-old woman, gravida 2, para 0, with no history of previous disease and no family history of congenital anomalies, smoker and with a BMI of 18.3 received a diagnosis of spontaneous twin pregnancy at 12 weeks. The assessment of chorionicity in this gestational age was however hampered by the presence of an hematoma measuring 44×38 mm separating the two membranes, thus preventing the identification of the "lambda" or "T" sign.

The anatomy scan at 20 weeks revealed two female fetuses, both presenting isolated levocardia (IL) with normal heart and situs inversus abdominalis with a left-sided liver and right-sided stomach and spleen (Fig. 1). Noteworthy, in one fetus (A) the gallbladder was not visible.

An amniocentesis was performed, with conventional cytogenetic evaluation indicating normal karyotype 46XX for both fetuses. No genetic anomaly was reported



© The Author(s) 2022. **Open Access** This article is licensed under a Creative Commons Attribution 4.0 International License, which permits use, sharing, adaptation, distribution and reproduction in any medium or format, as long as you give appropriate credit to the original author(s) and the source, provide a link to the Creative Commons licence, and indicate if changes were made. The images or other third party material in this article are included in the article's Creative Commons licence, unless indicated otherwise in a credit line to the material. If material is not included in the article's Creative Commons licence and your intended use is not permitted by statutory regulation or exceeds the permitted use, you will need to obtain permission directly from the copyright holder. To view a copy of this licence, wish http://creativecommons.org/licenses/by/4.0/. The Creative Commons Public Domain Dedication waiver (http://creativecommons.org/publicdomain/zero/1.0/) applies to the data made available in this article, unless otherwise stated in a credit line to the data.

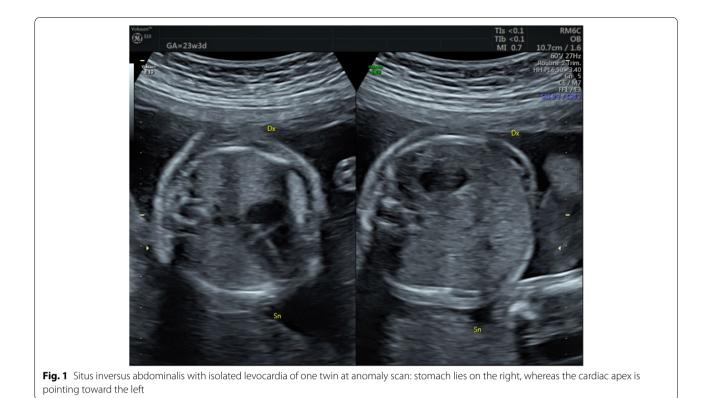

 Table 1
 Microsatellites analysis of twins and parents. Numbers
 A

indicate alleles

LOCUS	Mother	TWIN 1	TWIN 2	Father
D10S1248	12/15	12/14	12/12	12/14
vWA	16/17	17/17	17/17	17/17
D16S539	10/11	11/12	10/12	11/12
D2S1338	18/19	19/25	19/20	20/25
Amelogenin	XX	XX	XX	XY
D8S1179	12/16	12/15	12/14	14/15
D21S11	29/30	29/30	28/30	28/30
D18551	12/19	17/19	13.2/19	13.2/17
D22S1045	16/16	15/16	16/18	15/18
D19S433	12/15.2	12/15.2	12/12	12/16
TH01	9.3/9.3	8/9.3	7/9.3	7/8
FGA	20/25	20/24	24/25	23/24
D2S441	11/14	11/14	11/11	11/11
D3S1358	14/17	14/14	14/17	14/17
D1S1656	15/15.3	15/15.3	15/15.3	15/17.3
D12S391	17.3/20	18/20	18/20	18/18.3
SE33	15/30.2	18/30.2	15/18	18/26.2

with the Chromosomal Microarray Analysis (CMA). Zygosity was assessed by microsatellite analysis; as shown in Table 1, twins share only a fraction of paternal and maternal alleles, indicating dizygosity.

At 36 weeks one fetus was diagnosed to be growth restricted, having an abdominal circumference and an estimated fetal weight less than 3rd centile. At 37 weeks and 1 day, the pulsatility index (PI) of the umbilical artery of the growth restricted fetus, with an estimated fetal weight of 2171 g (below the 3rd centile, according to Hadlock growth chart), was 0.89 (corresponding to 46° centile), while the PI of the middle cerebral artery was 1.45 (26° centile). By contrast, the other twin had an estimated fetal weight of 2521 g with normal Doppler parameters. At 37 weeks and 3 days the mother underwent a scheduled cesarean delivery. The birthweight of the two female neonates were 2430 g and 2185 g.

The histological analysis of the placenta confirmed the monochorionicity of the twin pregnancy, revealing the juxtaposition of an amnion on each surface of the dividing membrane (Fig. 2: Hematoxillin-Eosin image obtained using ECLPISE Ni-U equipment, with $10 \times$ magnification, acquired through DS-Fi3 Nikon Digital Camera). The chorion was not visible between the two amnion surfaces, thus excluding the rare occurrence of partially fused placentas [2, 3]. Postnatally, by using DNA extracted from blood samples, the molecular analysis confirmed the dizygosity of the twins, as already previously determined through amniocentesis.

Moreover, the two babies turned out to have the same situs anomaly, with IL and situs inversus, thus confirming inversus. However, according to the variant classificaaddition, the twin whose gallbladder was not visualized

Fig. 2 Cross-section through the placental septal membrane

roll demonstrates a septum with two layers of amnion, without

intervening central chorion (Hematoxillin-Eosin image obtained

through DS-Fi3 Nikon Digital Camera)

using ECLPISE Ni-U equipment, with 10 x magnification, acquired

prenatally, developed jaundice with acholic stool in her neonatal period.

The complete abdominal scan performed at 20 days of extrauterine life showed a left sided, damage-free liver with regular size (lateral diameter of 6,3 cm), a reversed relation between superior mesenteric vein and artery and right-placed inferior vena cava in relation to the aorta. These findings perfectly fit with abdominalis situs inversus with isolated levocardia. The scan revealed for the first time a shriveled gallbladder, which led to the diagnosis of biliary atresia type IV associated with splenic malformations syndrome (Fig. 3). The clinical exome analysis was unable to identify the genetic cause of these abdominal abnormalities.

The twin with BASM at 38 days of extrauterine life underwent Kasai portoenterostomy, second-hand appendectomy and Ladd bridle dissection. Later, during the fifth month of extrauterine life, the baby was diagnosed to have a subclinical acute cholangitis, which was treated with continuous infusion of piperacillin tazobactam during hospitalization. Unfortunately, the baby had recurrent cholangitis during the whole first year of extrauterine life,

A systematic review was conducted using Pubmed, Scopus, OVID, and Cochrane Library electronic databases. The citations were identified with the use of a combination of the following key words: "monochorionic dizygotic twins"; "monochorionic dizygotic chimerism"; "monochorionic dizygotic freemartinism"; "spontaneous

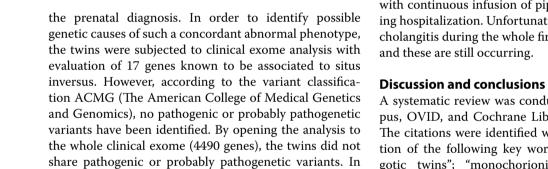

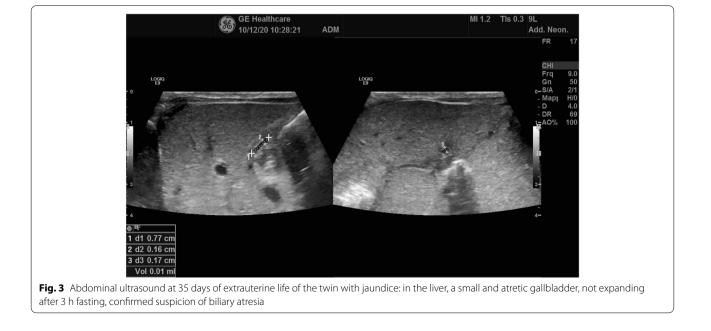

monochorionic dizygotic twins"; "spontaneous monochorionic heterosexual twins" from the inception of each database through January 2022. Only articles in English language were selected, while no restrictions for geographic location were applied (Supplementary material).

Overall 14 cases of spontaneously conceived and 4 cases of monochorionic dizygotic twins conceived after ovulation induction were identified. All available articles were case reports. A description of each case is provided in two tables: Table 2 describes case reports on spontaneously conceived monochorionic dizygotic twins [4-17], while Table 3 describes case reports on monochorionic dizygotic twins conceived after ovulation induction [18–21]. The mean maternal age at delivery in the group of spontaneously conceived monochorionic dizygotic twins was 31.08 weeks $(SD \pm 4.69)$. The sonographic assessment of chorionicity was established in the first trimester in 11 cases [5, 6, 8–16]. Follow-up scans revealed the following complications during pregnancy: 2 cases of Twin-to-Twin Transfusion syndrome (TTTS) [5, 14], 1 case of Twin Reversed Arterial Perfusion sequence (TRAP) [7], 1 case of Twin Anemia Polycythemia sequence (TAPS) [13] and 1 case of discordant growth pattern [10]. Sex discordance between twins in monochorionic pregnancy was reported in 4 cases [12, 13, 15, 16]. Amniocentesis was performed to validate dizygosity in 2 cases [12, 15], while in 1 case it was done to exclude trisomy 21 [6]. Out of 14 cases reported, 1 case underwent miscarriage after laser procedure performed at 18 weeks gestation for TTTS [5], 1 case underwent a voluntary termination of pregnancy because of the diagnosis of trisomy 21 in one twin [6], 6 cases had a cesarean delivery which occurred at a mean gestational age of 35.83 weeks (SD ± 2.31) [9, 11, 12, 14–16], 3 cases had a spontaneous vaginal delivery at a mean gestational age of 35 weeks (SD \pm 2.64) [7, 8, 10] and 3 cases did not report the delivery mode [4, 13, 17]. A monochorionic pregnancy was confirmed at gross examination in all cases. Dizygosity was demonstrated by the phenotypical evidence of sex discordance between twins in 2 cases [4, 13] and it was proven by cytogenetic analysis showing sex discordant karyotypes between twins in 3 cases [5, 7, 8]. Chimerism was found to be confined to blood in 6 cases [6, 8, 10, 14, 16, 17], to be present in a non-shared tissue in 3 cases [9, 12, 15] and it was detected in blood as well as in tissue in 1 case [11]. The mean maternal age at delivery in the group of monochorionic dizygotic twins conceived after ovulation induction was 31.00 weeks (SD \pm 3.36) [18-21]. The sonographic assessment of chorionicity was determined in the first trimester in all cases. No typical monochorionic complications were detected during the follow up scans. However, TAPS was found in one case at delivery [21]. Sex discordance between twins in monochorionic pregnancy was reported in 3 cases [18, 20, 21]. Invasive prenatal diagnosis aiming at validating dizygosity was performed in only one case [18]. Preterm delivery occurred in all cases; twins were delivered through cesarean section in 2 cases [19, 20]. A monochorionic pregnancy was confirmed at gross examination in all cases. Chimerism was found to be confined to blood in 2 cases [19, 20], to be present in a non-shared tissue in 1 case [18], and it was detected in blood as well as in tissue in 1 case [21]. In this review, we present a case of spontaneous monochorionic dizygotic twins with isolated levocardia and a normal cardiac structure, situs inversus abdominalis, discordant for abdominal anomalies, with only one twin affected by BASM. Moreover, we reviewed 14 cases of spontaneously conceived MCDZ twins [4-17]. Monochorionicity has been traditionally considered to be a guarantee of monozygosity. A growing body of evidence has now demonstrated that monochorionic twins could be dizygotic. A very rare phenomenon of "sesquizygosis" has been described in the literature [12]. In this case, the twins share the same haploid genome from one parent and, therefore, are intermediate between mono and dizygotic twinning. The microsatellite analysis of our twins excluded sesquizygosis (Table 1). A previous systematic review on this issue showed that assisted reproductive technology is the major responsible for the origin of this unusual way of twinning [1]. Several hypotheses have been advanced to explain a monochorionc dizygotic twin pregnancy: the fusion of the trophoblasts from two different embryos before implantation [22], the presence of binovular follicles where a single zona pellucida includes two distinct oocytes leading to close contact between embryos [19] and the penetration of an oocyte and second polar body surrounded by one zona pellucida by more than one sperm [23]. The chance of cell fusion seems to be small in a natural pregnancy, but not impossible to occur as proven by the number of cases found in our systematic research. Based on this review, this type of twinning is burdened by the same risk of pregnancy complications found in MCMZ pregnancies, i.e. TTTS, TRAP, TAPS and selective Fetal Growth Restriction (sFGR). These findings suggest the importance of a correct diagnosis of chorionicity in the first trimester of pregnancy, in order to timely and adequately manage possible complications. Chorionicity should be determined before 14 weeks of gestation, examining the dividing membrane carefully. In dichorionic diamniotic (DCDA) twin pregnancy, the twins are separated by a thick layer of fused chorionic membranes with two thin

Author	Publication year	Maternal age	US Chorionicity	US follow up	Invasive prenatal test	Outcome pregnancy	Gross examination of placenta	Postnatal test	Conclusion
Nylander [4]	1970	ŝ	1	1	1	Delivery of hetero- sexual monochori- onic twins: Twin A male, weighing 5 lb and 8 oz: Twin B female: weighing 3 lb and 14 oz	MC placenta	1	First case of MCDZ twins
Quintero [5]	2003	28	MC-DA (I trimes- ter)	18 w: stage I TTTS Laser ther- apy + reductive amniocentesis	1	miscarriage	MC placenta	Cytogenetic analysis: -Recipient twin: 46 XX karyotype -Donor twin: 46 XY karyotype Molecular analysis using multiple polymorphic microadellites confirmed dizy- gosity	First case of MCDZ pregnancy compli- cated by TTTS
Shalev [6]	2006	39	MC-DA (I and II trimesters)		AMNIOCENTESIS for maternal age (-normal male karyotype -47 XY + 21) CORDO- CENTESIS Blood chimerism	Termination of pregnancy: -normal fetus -abortus with physical features consistent with Down syndrome	MC placenta		Blood chimerism in MC DZ twins
Lattanzi [7]	2006	ŝ		27 w: TRAP s (- inhomogeneus mass without car- diac activity, con- taining large cystic spaces and no other recognizable visceral structures; -the other fetus: normal)	Not done	SVD at 32 w: -first baby: male, weighing 1850 gr, non external malformations -second twin:33 x 40 cm globular mass globular mass globular mass and hair by skin and hairs and hair glands, weighing 1070 gr, without upper or lower limbs	MC placenta	-peripheral blood: normal male karyotype in first twin -skin biopsy and inner mass con- nective tissue: homogeneous 46 XX karyotype	Sex discordance bw MC twins

Table 2 (continued) Author Pul	ued) Publication year Maternal age		US Chorionicity	US follow up	Invasive prenatal	Outcome	Gross	Postnatal test	Conclusion
					test	pregnancy	examination of placenta		
Hackmon [8]	2009	33	MC-DA at 12.6 w	1	Not done	SVD at 37 w	MC placenta	-buccal cell DNA: normal 46 XX karyotype in the girl and normal 46 XY in the boy -lymphocyte DNA: 46 XX [26]/46 XY [24] in the girl and 46 XY [25]/46 XX [25] in the boy	Sex discordance bw MC twins Blood chimerism
Umstad [9]	2012	36	MC-DA (12 w)	1	Not done	TTTS stage Quintero CD at 36 w after CCS	MC placenta	-Buccal cell DNA: 3 loci shared by the twins -Leukocyte DNA: 12 of 12 loci shared by the twins	MC Twins DZ in a nonshared tissue, apparently MZ in blood
Kanda [10]	2013	28	MC-DA (I trimes- ter)	Discordant growth Not done pattern	Not done	SVD at 36 w: -twin 1: pheno- typically normal, boy, birthweight 2944 gr -twin 2: pheno- typically normal, boy, birthweight 2502 gr	MC placenta	At 1 month of age: -blood karyotype (from lympho- cytes): 46 XY [5]/ 46 XY [25] in the boy; 46 XY [17]/ 46 XX [13] in the girl At 6 months of age: -skin fibroblasts karyotype: normal for both twins	Blood chimerism

Table 2 (continued)	iued)								
Author	Publication year Maternal age	Maternal age	US Chorionicity	US follow up	Invasive prenatal test	Outcome pregnancy	Gross examination of placenta	Postnatal test	Conclusion
Rodriguez –Bur- ittica [11]	2014	77	MC-DA	1	1	CD at 39 w: -male twin 2300 gr (at 2 months of age: critical aortic stenosis and glanular hypospa- dias) -girl 2100 gr	MC placenta	Male twin: -blood karyotype: 46 XY [14]/ 46 XX [16] -skin karyotype: 46 XY [18]/ 46 XX [12] -blood interphase FISH X/Y analysis: 46 XY in 43% 46 XX in 57% Female twin: -blood karyotype: 46 XX in 21] -blood interphase FISH X/Y analysis: 46 XX in 44.5% 46 XY in 55.5%	Blood and tissue (skin) chimerism
Gabbett [12]	2019	28	MC-DA (I trimes- ter)	Follow up scans: sex discordance bw twins	AMNIOCENTESIS to validate zygo- sity: 46 XY 46 XY chimerism in each twin	CD at 33 w: Twin1 phenotypi- cally male Twin 2 phenotypi- cally female	MC placenta	Twin 2: At 4 w of age a below shoulder amputation due to right brachial artery thrombo- artery thrombo- artery thrombo- artery thrombo- artery thrombo- dae: prophylactic oophorectomy due to gonadal dysgenesis	Sesquizygatic twin- ning

Table 2 (continued)	ued)								
Author	Publication year Maternal age US Chorionicity	Maternal age	US Chorionicity	US follow up	Invasive prenatal test	Outcome pregnancy	Gross examination of placenta	Postnatal test	Conclusion
K. Chen [13]	2020	32	MC-DA at 14 w	Follow up scans: sex discordance bw twins At 28 + 6 TAPS	Not done	Delivery at 31 + 2 w (following CCS and Magnesium sulfate); TAPS confirmed after birth: -Hb 25.2 g/dL in recipient twin -Hb 7.5 g/dL in donor twin Sex discordance confirmed post- natally	MC placenta	Not done	First case of TAPS in MC DZ twins diag- nosed prenatally
Armitage [14]	2020	1	MC-DA (1 trimester	Follow up scans: TTTS from II trimester	1	CD at 35 w: 2 female twins	MC placenta	Twin A: bilateral retinoblastoma at 7 months of age Test on peripheral blood and skin blood and skin biodot and skin biodot the RBP 1 patho- genetic variant in blood the RBP 1 patho- genetic variant in blood only	Blood confined chimerism

	505								
Author	Publication year Maternal age US	Maternal age		Chorionicity US follow up	Invasive prenatal Outcome test pregnancy	Outcome pregnancy	Gross examination of placenta	Postnatal test	Conclusion
Daum [15]	2020	œ	MC-DA	NT: normal Anom- aly scan at 17 w: female and male fetuses without malformations	AMNIOCENTE- SIS to validate zygosity: Dizygotic twins, female and male, with normal karyotypes	CD at 34 w because of TAPS: -girl, weighing 21.8 g/dL boy, weighing 2130 gr, with Hb 10.2 g/dL	MC placenta	Cord blood karyo- type: blood chimeri -male: chimerism with 17% 46 XX -female: chimer- ism with 27% 46 XY 46 XY -female: 1% chi- merism -female: 1% chi- merism -female: 5% chi- merism (46 XY) -female: 5% chi- merism (46 XY)	Non confined blood chimerism

Table 2 (continued)

Table 2 (continued)	ued)								
Author	Publication year Maternal age US	Maternal age	Chorionicity	US follow up	Invasive prenatal Outcome test pregnanc	Outcome pregnancy	Gross examination of placenta	Postnatal test	Conclusion
Yoshida [16]	2021	œ	MC-DA (1 trimes- ter)	Follow up scans: sex discordance bw twins	Т	CD at 38 w Twin A: pheno- typically female newborn, weigh- ing 2612 gr, Twin B: phenotypi- born, weighing 2458 gr 2458 gr	MC placenta	Karyotyping on umbilical cord: chimeric karyotypes Twin A 46,XX [15]/46,XY [15] Twin B 46,XY [211]/46,XX [9] At 7 months of performed from blood sam- ples: chimerich karyotypes: Twin A 46,XY [11] At 1 year-old karyotyping from buccal swab cells: normal female and normal female karyotypes: Twin A 46,XX [98]/46,XY [2] At 3 years of age: blood group: Twins with B/0 chimera	Sex discordant MC DZ twins with chi- meric blood group types

Trombetta et al. BMC Pregnancy and Childbirth (2022) 22:564

Author	Publication year Maternal age US	Maternal age		Chorionicity US follow up	Invasive prenatal Outcome test pregnancy	Outcome pregnancy	Gross examination of placenta	Postnatal test	Conclusion
J. Chen [17]	2021	1	Т	1	1	Т	MC placenta	27 years after birth Blood confined Peripheral blood chimerism Buccal cells Twin 1 (male, proband's proband's DNA in different tissues Twin 2 (female, proband): 2 sets of DNA in her blood with 92.84 + 1.80% chimerism; no chimerism; no chimerism; no chimerism; no chimerism; no muccoa or endo- metrium	Blood confined chimerism

 Table 2
 (continued)

Trombetta et al. BMC Pregnancy and Childbirth (2022) 22:564

Table 3 Case rep	ports of monochoi	rionic dizygotic	twins conceived	Table 3 Case reports of monochorionic dizygotic twins conceived after ovulation induction	uction				
Author	Publication year Maternal age US chorionicity	Maternal age	US chorionicity	US follow up	Invasive prenatal Outcome test pregnanc	Outcome pregnancy	Gross examination of placenta	Postnatal test	Conclusion
Ginsberg [18]	2005	35	MC-DA () trimes- ter)	US 20 w: discord- ant sex	Chorionic villi sampling at 11 wk from two different placental areas: 46, XY for both fetuses Amniocentesis after US at 20wks: Twin A 46, XY; Twin A 46, XY; FISH on AF sam- ples: 4% of the cells demonstrat- ing chr Y in Twin B, diagnosis of Dizygosity.	Delivery 22wks, expired Normal anatomy both twins at the autopsy	MC placenta	ſ	MCDZ twins AF chimerism?
Aoki [19]	2006	27	MC-DA () trimes- ter)	1		CD at 34 w -Twin A, male, birthweight 2002 g. Blood group AB -Twin B, male, birthweight 2132 g. Blood group B	MC placenta	Chimerism blood group: -Twin A: AB (88%)/B(12%) -Twin B: B (99%)/ AB (1%) DNA polymor- phism analysis: 5 loci/9 loci differ- ent in peripheral lymphocytes and hair root cells. No chimerism.	Confined blood chi- merism in MC-DZ same gender twins

Author	Publication year	Maternal age	Publication year Maternal age US chorionicity	US follow up	Invasive prenatal Outcome test pregnanc	Outcome pregnancy	Gross examination of placenta	Postnatal test	Conclusion
Mayeur le bras [20]	2016	32	MC-DA (1 trimes- ter)	US 18 + 4 w: Twin B A female, Twin B male. Hospitaliza- tion at 25w for preterm labor: CCS prophylaxis, tocolysis.	Not performed (refused by the patient)	PPROM at 36 + 1 w: CD because of umbilical prolapse Twin A: female 2000 g; Twin B: male, birthweight 1970 g Normal genitalia in both twin	MC placenta A-V and A-A anastomoses	Blood chimerism on buccal cells. Cord blood chro- mosome analysis at birth: -Twin A (girl) 46,XX(11)/46,XX(8) Blood chromo- some analysis at 5 months: -Twin A (girl) 46,XX(11)/46,XX(5) 46,XX(11)/46,XX(5)	Confined blood chimerism in MC DZ twins
Suzuki [21]	2019	OR	MC-DA (1 trimes- ter)	Follow up: normal growth, no differ- ences in amniotic fluid	I	SVD at 33 + 1w TAPS found on the neonates -Male twin: birth- weight 1919 gr, polycythemia (Hb 23 g/dL) -Female twin: birthweight 1990 gr, anemia (Hb 8.6 g/dL)	MC placenta	Blood chimerism analyzed with FISH: - 46% of the male's lym- phocytes XX kary otype - 36.6% of the female's lymphocytes XY kary otype Buccal mucosa: - male: 98 XX cells, 2 XY cells	MC twins with TAPS

Table 3 (continued)

amniotic layers, one on each side (the so-called "full lambda" sign), while in monochorionic diamniotic (MCDA) pregnancy only two thin amniotic layers separate the two fetuses (the T-sign). In this case report the ultrasonographic examination of these signs was prevented by the presence of a large hematoma at the site of insertion of the amniotic membrane into the placenta. Since 3% of monochorionic pregnancies have two placental masses (also defined "bipartite placenta" [24]) on ultrasound and dichorionic placentae are commonly appearing as a single mass, the reliability of the number of placental masses at ultrasound is questionable. Therefore, we did not consider this feature for the diagnosis of chorionicity. Interestingly, bipartite placenta seems to have some relevant clinical implications. A recent study found bipartite placenta in five MCDA pregnancies and showed that this occurrence was associated with a higher rate of complications, such as TTTS and sFGR and might impair prenatal surgical interventions [24]. The diagnosis of monochorionicity is even more important in the context described in our case report, since sex discordance of twins could lead to the automatic assumption of dichorionicity. Chimerism is characterized by cells originating from more than one genetically distinct zygote. Chimerism was found in most reviewed cases. Blood confined chimerism is likely to be consequent to the blood sharing between the dizygotic twins via the unique placenta. It has been theorized that the "outer cell mass" of the two distinct dizygotic embryos undergo fusion with the development of a single chorion and anastomoses. However, in 21.42% of cases tissue chimerism was found, which is more difficult to explain [9, 11, 15]. It is unknown whether chimerism has clinical consequences. Bogdanova et al. reported a possible case of human freemartinism in a female twin with aplasia of the uterus [25]. According to the Author the lack of Mullerian structures in this female was caused by her exposition to the effect of the Mullerian inhibiting substance transferred from the male twin via the common placenta in early pregnancy. Recently, Peters et al. investigated whether there is a prevalence of male microchimerism in women with Mayer-Rokitansky-Küster-Hauser (MRKH) syndrome [26]. However, their observational case-control study, involving 95 women with MRKH syndrome and 99 control women, showed that the prevalence of male microchimerism was significantly higher in the control group than in the MRKH group, thus rejecting the initial hypothesis. We compared our case report with the cases of spontaneously conceived MCDZ twins present in our systematic review. Molecular analysis performed on tissue and blood samples of the two female twins confirmed dizygosity. What is peculiar of our case report, is the very rare anomaly shared by both twins, though in a different way. Both have IL and situs inversus abdominalis, but only one twin is affected by biliary atresia with splenic malformation syndrome. No genetic cause of these abnormalities was identified by clinical exome analysis; but this should not rule out genetic determinants of the phenotypic abnormalities. There are indeed several distinct methodological features able to explain the non-identification of genetic causes. Among them, the fact that the clinical exome evaluates only genes known to be associated to human diseases or the possibility that the putative causative variant might be located in control regions of gene expression (promoter or enhancers, for example), not analyzed by the exome approach. Biliary atresia is recognized as a key feature in two distinct types of syndromes: the Cat-eye syndrome (CES) and the Biliary Atresia Splenic Malformation (BASM) syndrome. The first one is determined by an euploidy of chromosome 22 and patients affected typically have coloboma, cardiac anomalies and anorectal malformations. On the other hand, BASM is characterized by a constellation of visceral anomalies in different combinations. Patients with BASM could have polysplenia, asplenia or double spleen, situs inversus with and without malrotation; preduodenal portal vein, a complete absence of intrahepatic vena cava and cardiac anomalies. According to some researchers [27, 28] the association between BA and laterality defects of the abdominal viscera may suggest a defect in the embryonic development to explain the etiology of BASM. The bile duct development begins at 4 gestational weeks and ends at about 13 weeks; in the same period laterality defects, such as development of left-right axis reversal (GA 2-3 weeks), splenic malformations (GA 3-6 weeks), preduodenal portal vein (GA 4-8 weeks), and interrupted vena cava (GA 6-8 weeks) are thought to occur [27]. A recent metanalysis, aiming at analyzing the characteristics of biliary atresia in twins, found that 97% of twins were discordant for the anomaly. In more than half of the cases twins were monozygotic, thus indicating that zygosity is not the main causative factor of the onset of the disease [29]. However, even assuming the role of epigenetic factors in the pathogenesis of BA, our case report still remains a fascinating enigma. It is hard to find an explanation of why two monochorionic dizygotic sex concordant twins should share a very rare laterality anomaly of the abdominal viscera, sparing one twin from developing biliary atresia. The main strength of this study is the singularity and originality of our case report, where two MCDZ twins share the same malformation in a slight different way, with important clinical consequences on one twin.

Moreover, we did a comprehensive systematic review on MCDZ pregnancies naturally conceived, which is the first in the literature to the best of our knowledge. It is interesting to note that when spontaneously conceived MCDZ pregnancies were affected by a malformation, this was present in one twin only, according to our review. Our case report is therefore unique. However, some limitations should be recognized too. First of all, we did not perform the whole exome sequencing, thus preventing the possibility to identify some variants located in control region of gene expression. In addition we did not investigate the occurrence of chimerism, either in blood and in other different tissues.

In conclusion, spontaneously conceived MC-DZ twins are a rare condition, with only 14 cases described in literature. The evidence so far suggests the importance to timely diagnose the chorionicity, in order to adequately manage the typical complications associated with monochorionicity. Furthermore, the clinician should keep in mind that monochorionicity does not always correspond to monozygosity. Rarely, MC twins could be DZ, even in naturally conceived pregnancies, as shown in this comprehensive review. It is still unclear how this unusual type of twinning can occur in spontaneous conception. The mystery deepens considering the peculiarity of our case report, where the two MCDZ twins share a very rare anomaly, for which no genetic cause has been found through clinical exome analysis.

Abbreviations

MC-DZ: Monochorionic dizygotic; ART: Assisted reproductive technology; BASM: Biliary atresia with splenic malformation syndrome; IL: Isolated levocardia; CMA: Chromosomal Microarray Analysis; PI: Pulsatility index; ACMG: The American College of Medical Genetics and Genomics; TTTS: Twin-to-Twin Transfusion syndrome; TRAP: Twin Reversed Arterial Perfusion sequence; TAPS: Twin Anemia Polycythemia sequence; MCMZ: Monochorionic monozygotic; sFGR: Selective fetal growth restriction; DCDA: Dichorionic diamniotic; MCDA: Monochorionic diamniotic; MRKH: Mayer–Rokitansky–Küster–Hauser; CES: Cateye syndrome; BA: Biliary atresia.

Supplementary Information

The online version contains supplementary material available at https://doi. org/10.1186/s12884-022-04866-x.

Additional file 1: Supplementary figure S1. Flow diagram of inclusion of articles.

Acknowledgements Not applicable.

not applicable.

Authors' contributions

LD, SX and GT managed the pregnancy antenatally. SX, GT and GD wrote the manuscript. DF, ED and GD performed the genetic analysis. SX performed the literature review, GT was responsible for acquisition and interpretation of the images. GD and LD revised the manuscript. All authors read and approved the final manuscript.

Page 15 of 16

Funding

Funding information is not applicable.

Availability of data and materials

The datasets used and/or analysed during the current study are available from the corresponding author on reasonable request.

Declarations

Ethics approval and consent to participate

Not applicable.

Consent for publication

The patient signed informed consent for the publication of this case report and any associated images. A copy of the consent form is available for review by the Editor of this journal.

Competing interests

The authors declare that they have no competing interests.

Author details

¹Department of Gynecology and Obstetrics, School of Medicine of Udine, Udine, Italy. ²Istituto Di Genetica Medica, Azienda Sanitaria Universitaria Friuli Centrale, Udine, Italy. ³Dipartimento Di Area Medica, Università Degli Studi Di Udine, Udine, Italy. ⁴Department of Gynecology and Obstetrics, Azienda Sanitaria Universitaria Friuli Centrale, Presidio Ospedaliero Santa Maria della Misericordia, Udine, UD, Italy.

Received: 18 February 2022 Accepted: 23 June 2022 Published online: 14 July 2022

References

- Peters HE, König TE, Verhoeven MO, Schats R, Mijatovic V, Ket JC, Lambalk CB. Unusual Twinning Resulting in Chimerism: A Systematic Review on Monochorionic Dizygotic Twins. Twin Res Hum Genet. 2017;20(2):161–8. https://doi.org/10.1017/thg.2017.4. Epub 2017 Feb 27. PMID: 28236812.
- Lopez-Tello J, Sferruzzi-Perri AN. Fused placentas: till birth do us part. Placenta. 2021;1(103):177–9. https://doi.org/10.1016/j.placenta.2020.10. 036. Epub 2020 Nov 2. PMID: 33157350.
- Galjaard S, Moerman P, Corveleyn A, Devlieger R, Lewi L. Partial monochorionic and monoamniotic twin pregnancies: a report of two cases. Ultrasound Obstet Gynecol. 2014;44:722–4. https://doi.org/10.1002/uog. 13403.
- Nylander PP, Osunkoya BO. Unusual monochorionic placentation with heterosexual twins. Obstet Gynecol. 1970;36(4):621–5. PMID: 5506469.
- Quintero RA, Mueller OT, Martínez JM, Arroyo J, Gilbert-Barness E, Hilbelink D, Papenhausen P, Sutcliffe M. Twin-twin transfusion syndrome in a dizygotic monochorionic-diamniotic twin pregnancy. J Matern Fetal Neonatal Med. 2003;14(4):279–81. https://doi.org/10.1080/jmf.14.4.279. 281. PMID: 14738176.
- Shalev SA, Shalev E, Pras E, Shneor Y, Gazit E, Yaron Y, Loewenthal R. Evidence for blood chimerism in dizygotic spontaneous twin pregnancy discordant for Down syndrome. Prenat Diagn. 2006;26(9):782–4. https:// doi.org/10.1002/pd.1503. PMID: 16927328.
- Lattanzi W, De Vincenzo RP, De Giorgio F, Stigliano E, Capelli A, Arena V. An acephalus acardius amorphous fetus in a monochorionic pregnancy with sex discrepancy. Twin Res Hum Genet. 2006;9(5):697–702. https://doi.org/ 10.1375/183242706778553453. PMID: 17032553.
- Hackmon R, Jormark S, Cheng V, O'Reilly Green C, Divon MY. Monochorionic dizygotic twins in a spontaneous pregnancy: a rare case report. J Matern Fetal Neonatal Med. 2009;22(8):708–10. https://doi.org/10.1080/ 14767050902763159. PMID: 19562637.
- Umstad MP, Short RV, Wilson M, Craig JM. Chimaeric twins: why monochorionicity does not guarantee monozygosity. Aust N Z J Obstet Gynaecol. 2012;52(3):305–7. https://doi.org/10.1111/j.1479-828X.2012.01445.x. Epub 2012 May 8. PMID: 22563999.
- Kanda T, Ogawa M, Sato K. Confined blood chimerism in monochorionic dizygotic twins conceived spontaneously. AJP Rep. 2013;3(1):33–6.

https://doi.org/10.1055/s-0032-1331377. Epub 2013 Jan 2. PMID: 23943707; PMCID: PMC3699156.

- Rodriguez-Buritica D, Rojnueangnit K, Messiaen LM, Mikhail FM, Robin NH. Sex-discordant monochorionic twins with blood and tissue chimerism. Am J Med Genet A. 2015;167A(4):872–7. https://doi.org/10.1002/ ajmg.a.37022. Epub 2015 Feb 23. PMID: 25708669.
- Gabbett MT, Laporte J, Sekar R, Nandini A, McGrath P, Sapkota Y, Jiang P, Zhang H, Burgess T, Montgomery GW, Chiu R, Fisk NM. Molecular Support for Heterogonesis Resulting in Sesquizygotic Twinning. N Engl J Med. 2019;380(9):842–9. https://doi.org/10.1056/NEJMoa1701313. PMID: 30811910.
- Chen K, Kuhlmann R, Bell A, Rader J, Baumgartner M, Lemmens K, Merrill D. Twin anemia-polycythemia sequence in sex-discordant monochorionic dizygotic twins. Ultrasound Obstet Gynecol. 2020;56(3):461–2. https://doi.org/10.1002/uog.22073. PMID: 32395871.
- Armitage AM, Kundra MA, Ghiam N, Atwal PS, Morel D, Hruska KS, Torene R, Harbour JW, Forghani I. Chimerism involving a RB1 pathogenic variant in monochorionic dizygotic twins with twin-twin transfusion syndrome. Am J Med Genet A. 2021;185(1):208–12. https://doi.org/10.1002/ajmg.a. 61913. Epub 2020 Oct 9. PMID: 33037780.
- Daum H, Frumkin A, Meiner V, Werner M, Macarov M, Gillis D, Israel S, Abed El Latif M, Meir K, Gielchinsky Y. Non-confined long-standing blood chimerism in a spontaneous monochorionic dizygotic twin pregnancy. Int J Gynaecol Obstet. 2020;148(3):399–400. https://doi.org/10.1002/ijgo. 13022. Epub 2019 Nov 26. PMID: 31671208.
- Yoshida A, Kaji T, Sogawa E, Yonetani N, Suga K, Nakagawa R, Iwasa T. Monochorionic Dizygotic Twins Conceived Spontaneously Showed Chimerism in Karyotype and Blood Group Type. Twin Res Hum Genet. 2021;24(3):184–6. https://doi.org/10.1017/thg.2021.20. Epub 2021 Jun 15. PMID: 34127172.
- Chen J, Xu J, Chen ZH, Yin MN, Guo XY, Sun L. Case Report: Identification of Germline Chimerism in Monochorionic Dizygotic Twins. Front Genet. 2021;19(12):744890. https://doi.org/10.3389/fgene.2021.744890. PMID:34 868215;PMCID:PMC8641794.
- Ginsberg NA, Ginsberg S, Rechitsky S, Verlinsky Y. Fusion as the etiology of chimerism in monochorionic dizygotic twins. Fetal Diagn Ther. 2005;20(1):20–2. https://doi.org/10.1159/000081363. PMID: 15608454.
- Aoki R, Honma Y, Yada Y, Momoi MY, Iwamoto S. Blood chimerism in monochorionic twins conceived by induced ovulation: case report. Hum Reprod. 2006;21(3):735–7. https://doi.org/10.1093/humrep/dei379. Epub 2005 Nov 3. PMID: 16269445.
- Mayeur Le Bras A, Petit F, Benachi A, Bedel B, Oucherif S, Martinovic J, Armanet N, Tosca L, Gautier V, Parisot F, Labrune P, Tachdjian G, Brisset S. Confined blood chimerism in a monochorionic dizygotic sex discordant twin pregnancy conceived after induced ovulation. Birth Defects Res A Clin Mol Teratol. 2016;106(4):298–303. https://doi.org/10.1002/bdra. 23457. Epub 2016 Mar 2. PMID: 26931099.
- Suzuki T, Kagami K, Mitani Y, Yamazaki R, Ono M, Fujiwara H. Twin anemia-polycythemia sequence with blood chimerism in monochorionic dizygotic opposite-sex twins. J Obstet Gynaecol Res. 2019;45(6):1201–4. https://doi.org/10.1111/jog.13949. Epub 2019 Feb 28. PMID: 30821075.
- Souter VL, Kapur RP, Nyholt DR, Skogerboe K, Myerson D, Ton CC, Opheim KE, Easterling TR, Shields LE, Montgomery GW, Glass IA. A report of dizygous monochorionic twins. N Engl J Med. 2003;349(2):154–8. https://doi. org/10.1056/NEJMoa030050. PMID: 12853588.
- Dyban AP, De Sutter P, Dozortsev D, Verlinsky Y. Visualization of second polar body chromosomes in fertilized and artificially activated mouse oocytes treated with okadaic acid. J Assist Reprod Genet. 1992;9(6):572–9. https://doi.org/10.1007/BF01204256. PMID: 1299391.
- Walter A, Strizek B, Berg C, Geipel A, Gembruch U, Engels AC. Outcome of monochorionic twins with prenatally diagnosed bipartite placenta. Arch Gynecol Obstet. 2020;302(6):1549–52. https://doi.org/10.1007/s00404-019-05364-w. Epub 2019 Nov 25. PMID: 31768742.
- Bogdanova N, Siebers U, Kelsch R, Markoff A, Röpke A, Exeler R, Tsokas J, Wieacker P. Blood chimerism in a girl with Down syndrome and possible freemartin effect leading to aplasia of the Müllerian derivatives. Hum Reprod. 2010;25(5):1339–43. https://doi.org/10.1093/humrep/deq048. Epub 2010 Feb 26. PMID: 20190264.
- Peters HE, Johnson BN, Ehli EA, Micha D, Verhoeven MO, Davies GE, Dekker JJML, Overbeek A, Berg MHVD, Dulmen-den Broeder EV, Leeuwen FEV, Mijatovic V, Boomsma DI, Lambalk CB. Low prevalence of male

microchimerism in women with Mayer-Rokitansky-Küster-Hauser syndrome. Hum Reprod. 2019;34(6):1117–25. https://doi.org/10.1093/ humrep/dez044. PMID:31111890; PMCID:PMC6554047.

- Mysore KR, Shneider BL, Harpavat S. Biliary Atresia as a Disease Starting In Utero: Implications for Treatment, Diagnosis, and Pathogenesis. J Pediatr Gastroenterol Nutr. 2019;69(4):396–403. https://doi.org/10.1097/MPG. 000000000002450. PMID:31335837; PMCID:PMC6942669.
- Davenport M, Muntean A, Hadzic N. Biliary Atresia: Clinical Phenotypes and Aetiological Heterogeneity. J Clin Med. 2021;10(23):5675. https://doi. org/10.3390/jcm10235675. PMID:34884377; PMCID:PMC8658215.
- Xu X, Zhan J. Biliary atresia in twins: a systematic review and meta-analysis. Pediatr Surg Int. 2020;36(8):953–8. https://doi.org/10.1007/s00383-020-04690-4. Epub 2020 Jun 5. PMID: 32504124.

Publisher's Note

Springer Nature remains neutral with regard to jurisdictional claims in published maps and institutional affiliations.

Ready to submit your research? Choose BMC and benefit from:

- fast, convenient online submission
- thorough peer review by experienced researchers in your field
- rapid publication on acceptance
- support for research data, including large and complex data types
- gold Open Access which fosters wider collaboration and increased citations
- maximum visibility for your research: over 100M website views per year

At BMC, research is always in progress.

Learn more biomedcentral.com/submissions

